© K. C. Toverud

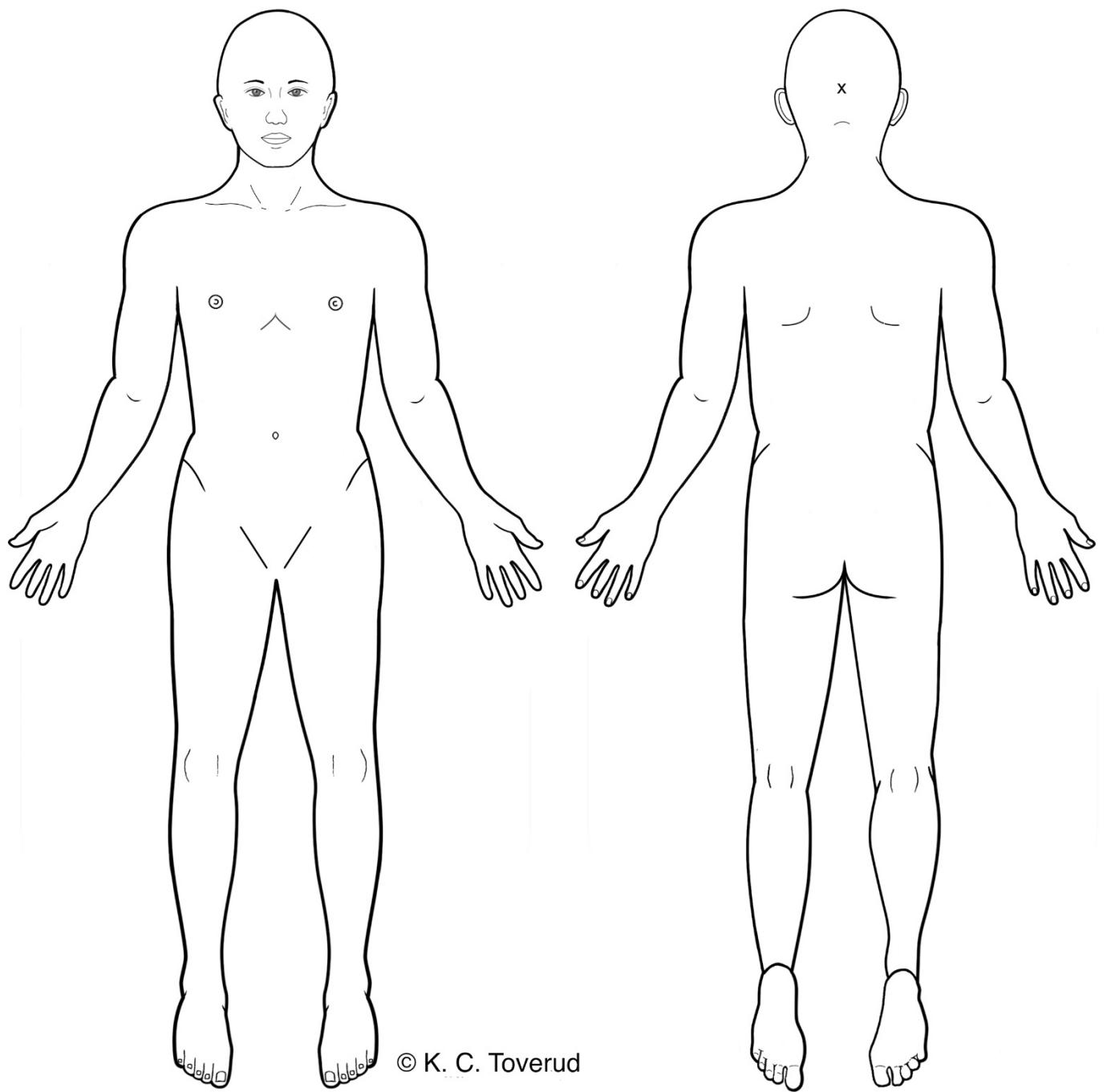

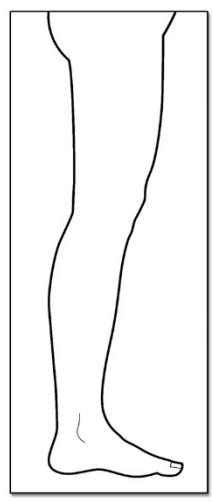

Venstre ben innside



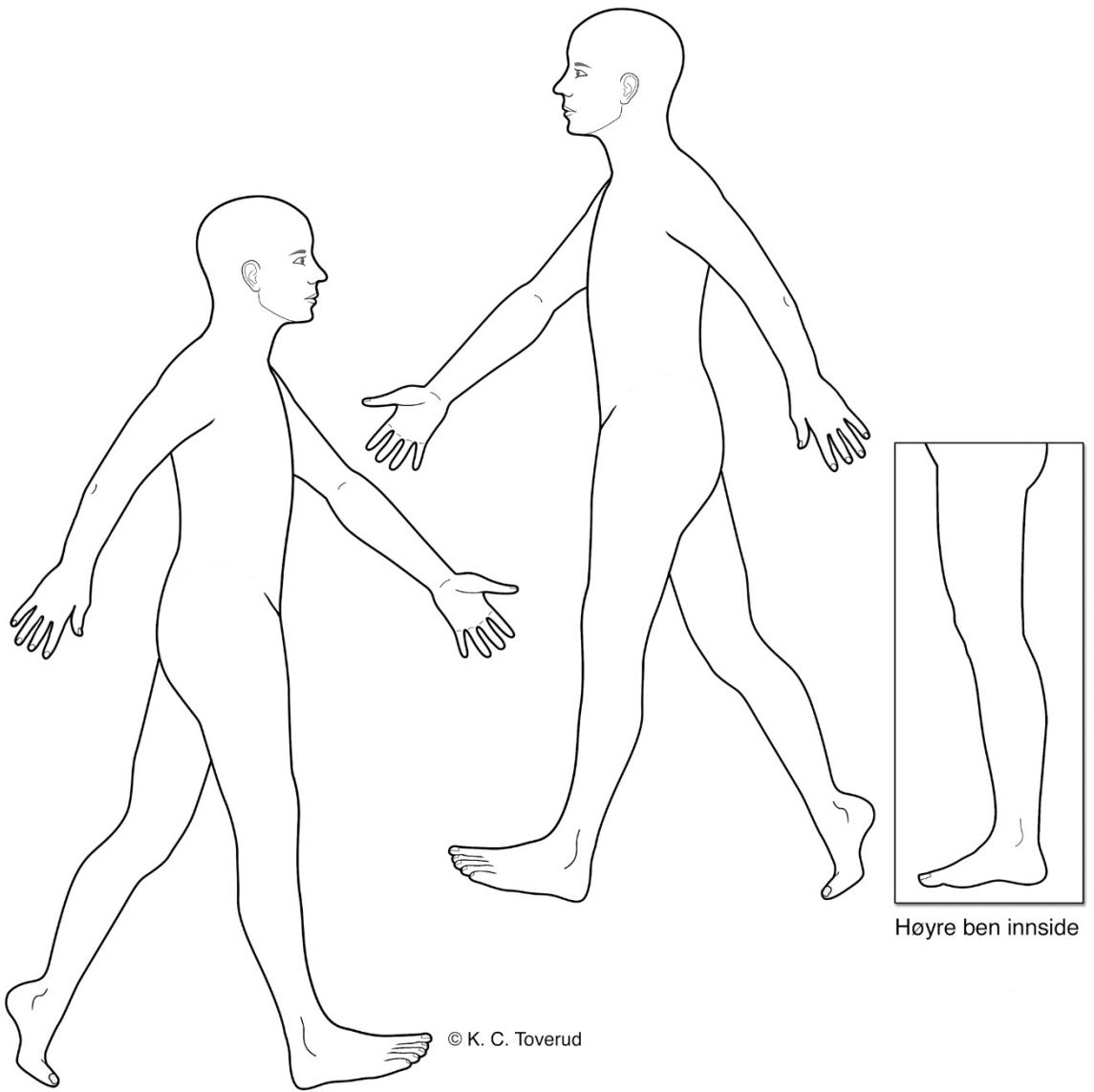

© K. C. Toverud



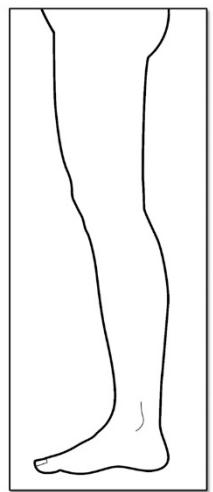

Høyre ben innside



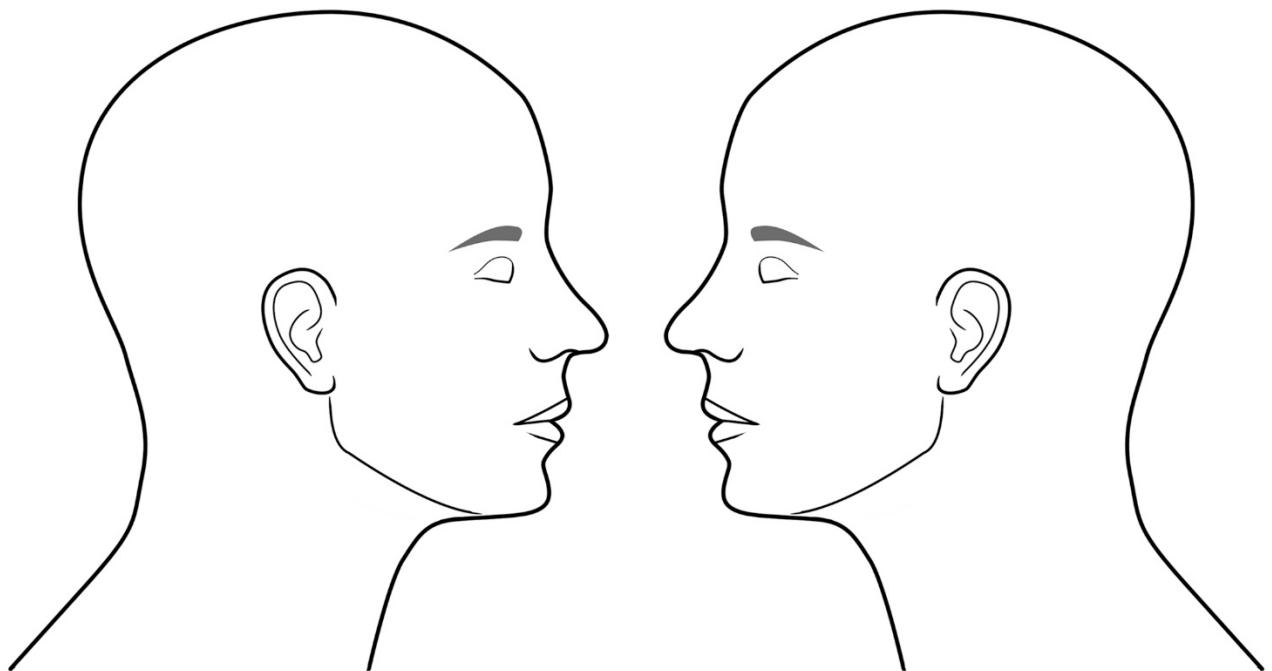

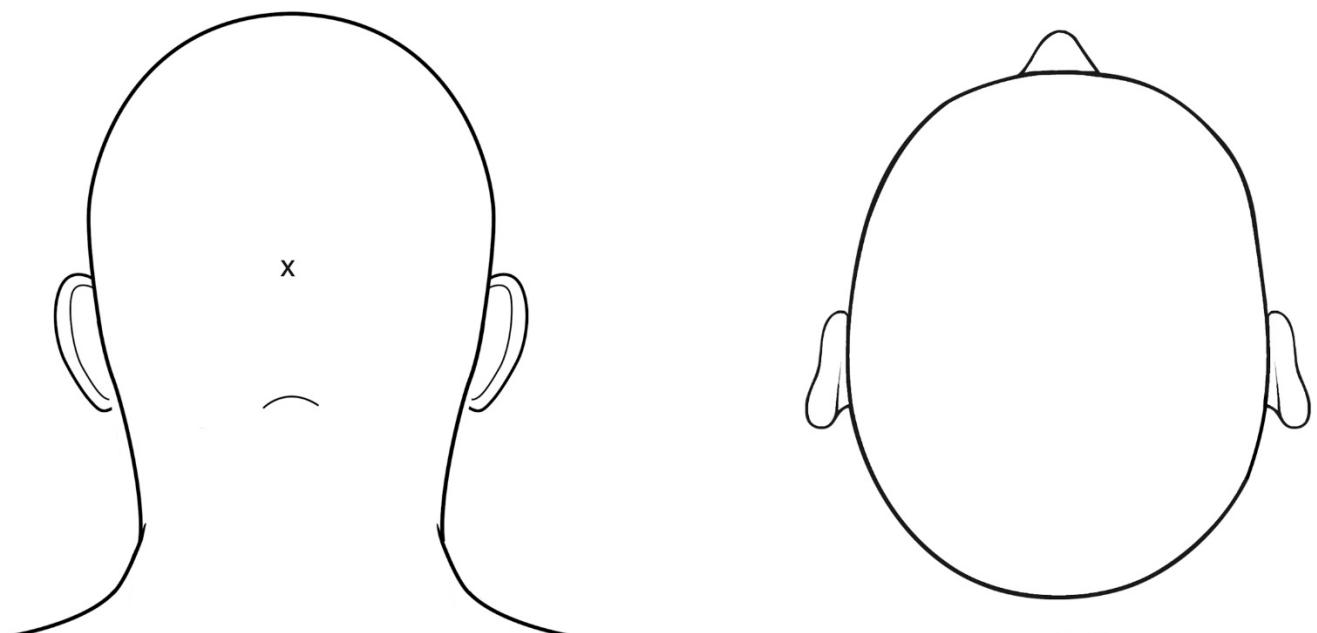

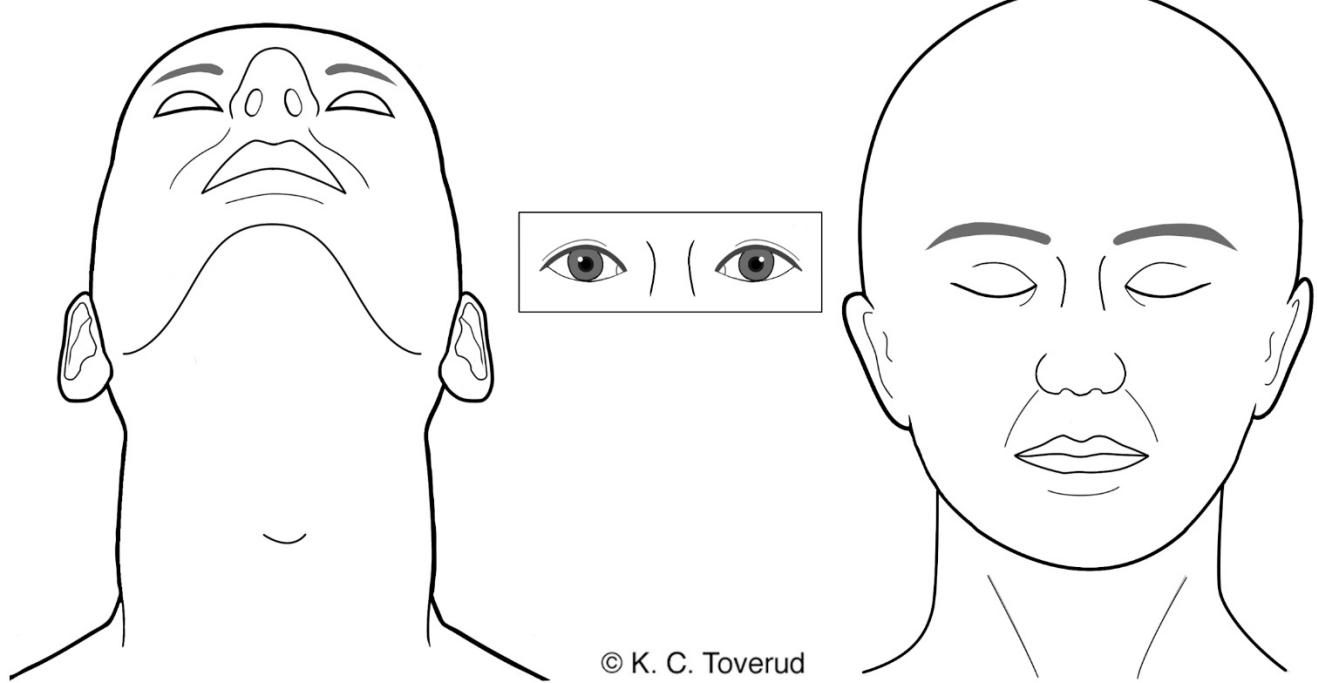

© K. C. Toverud



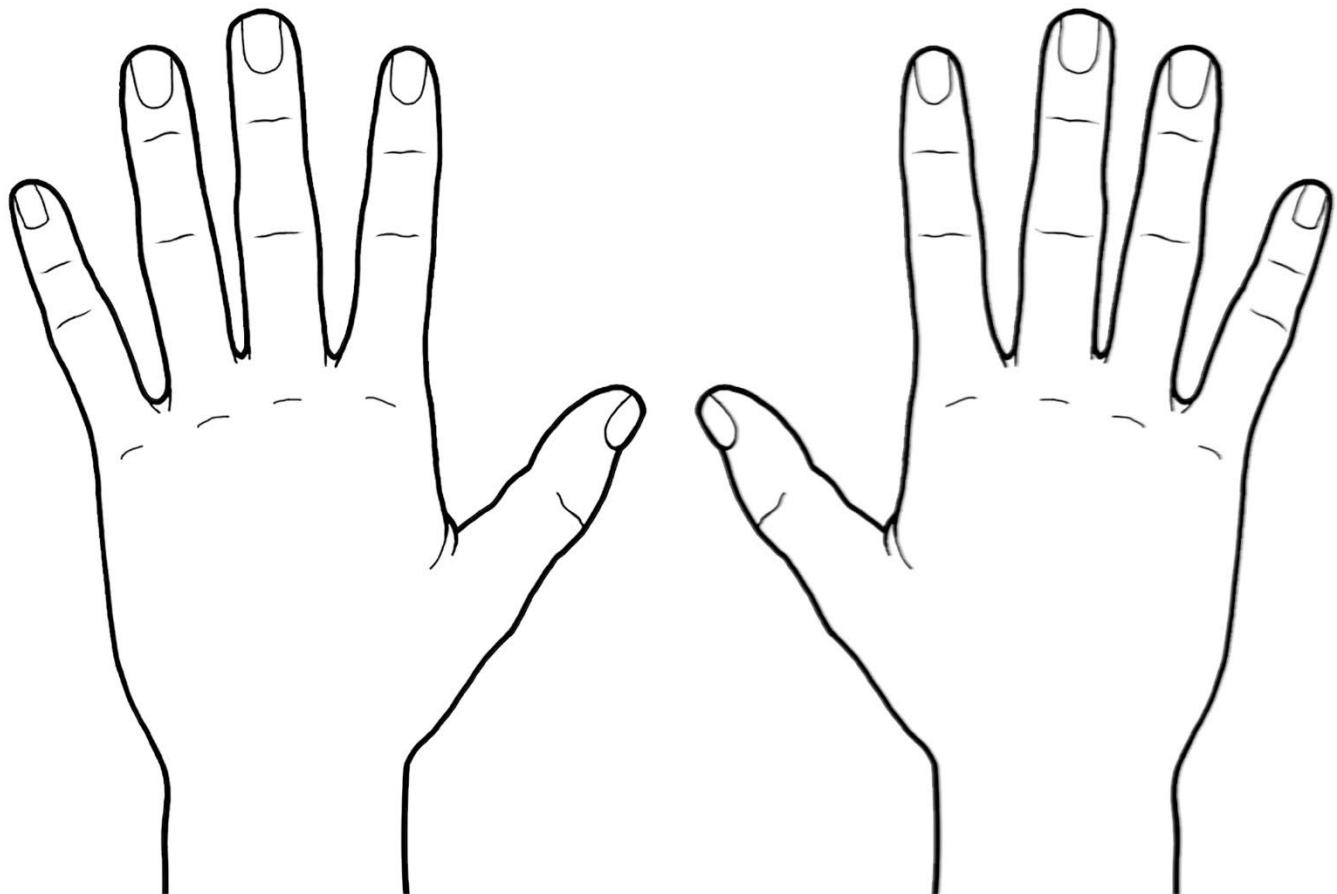

© K. C. Toverud

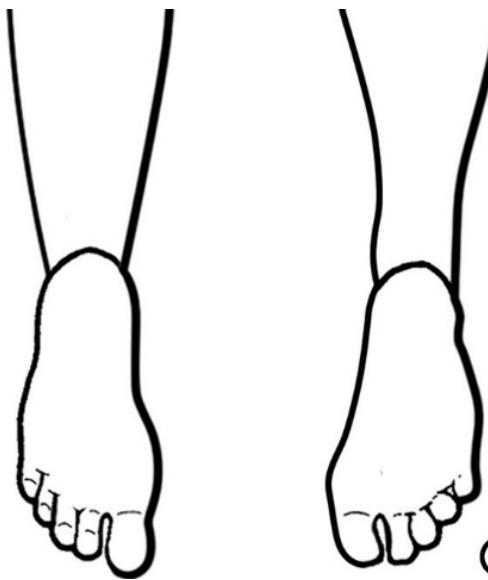

© K. C. Toverud

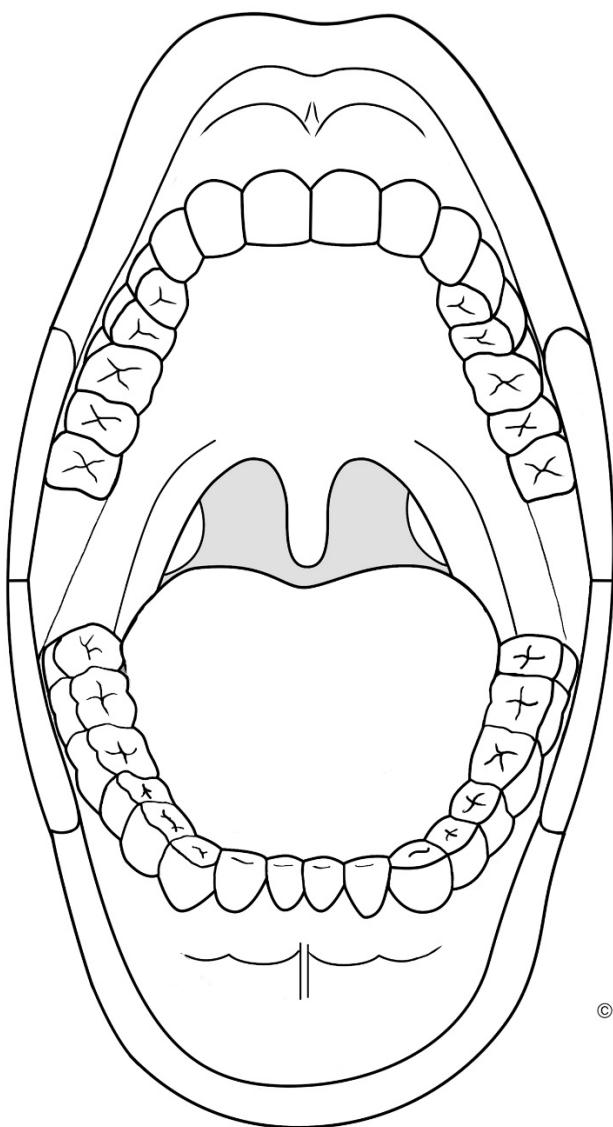

© K. C. Toverud

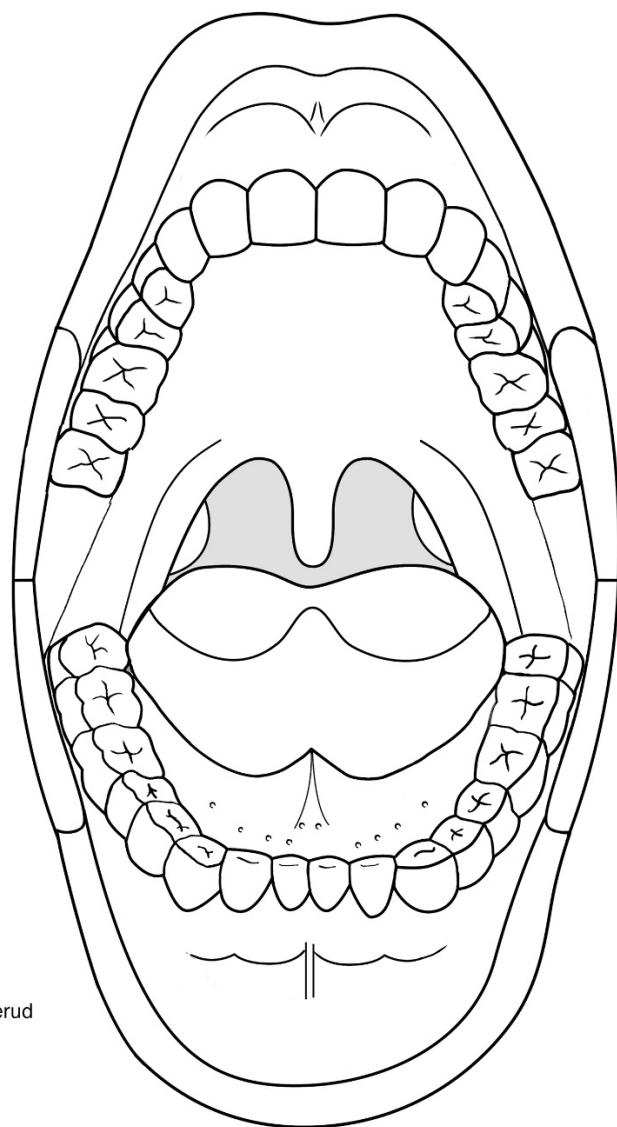

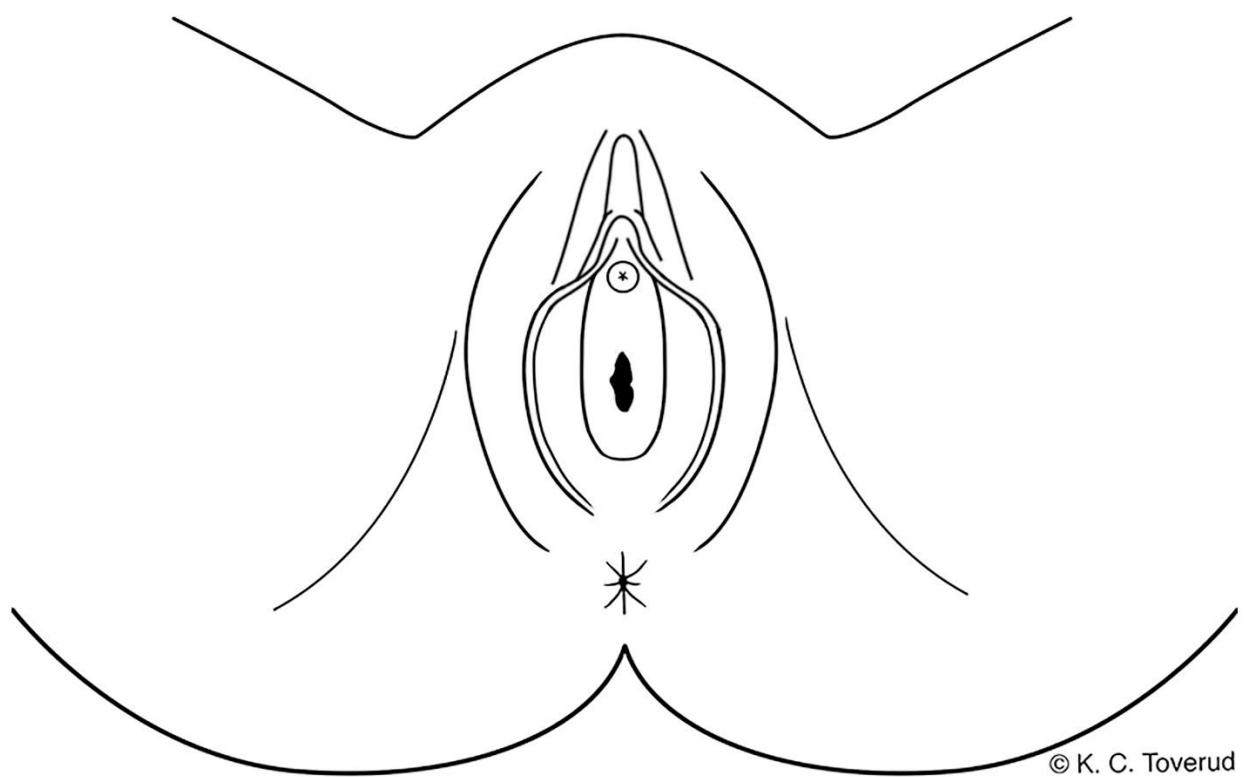

© K. C. Toverud



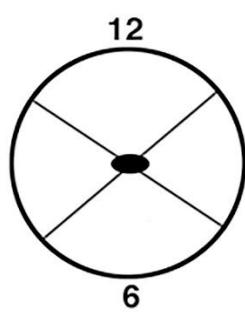

Endetarm / analkanal



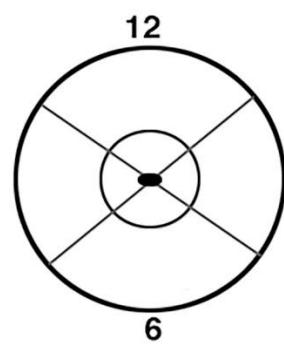

Livmorhals og skjede



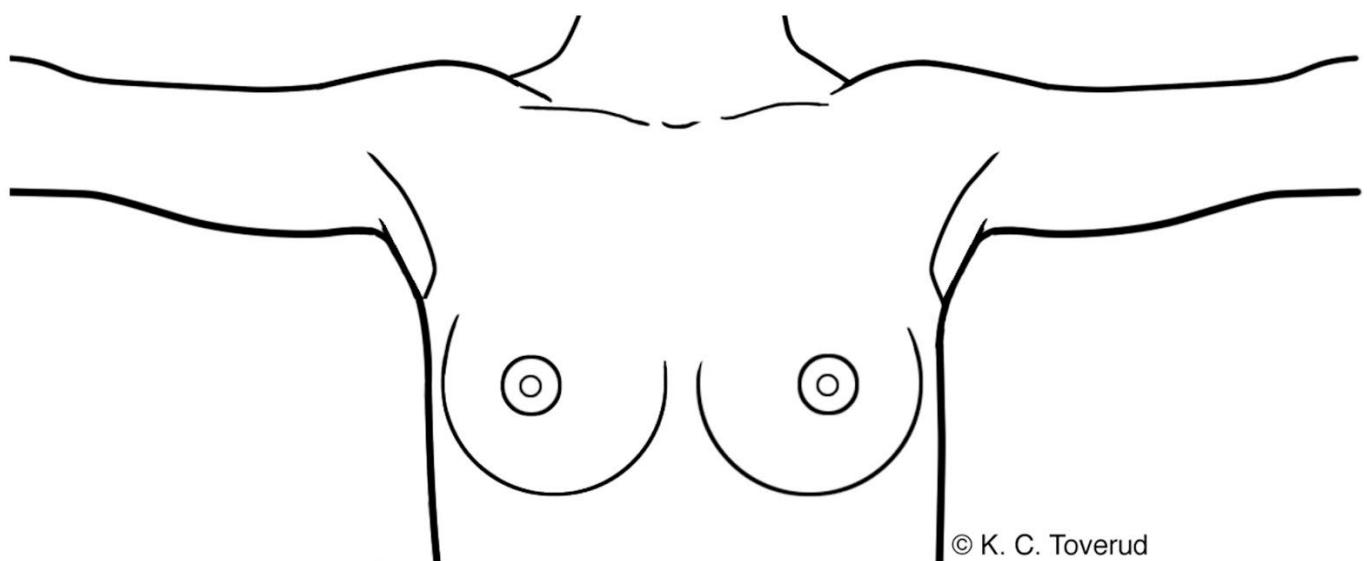

© K. C. Toverud



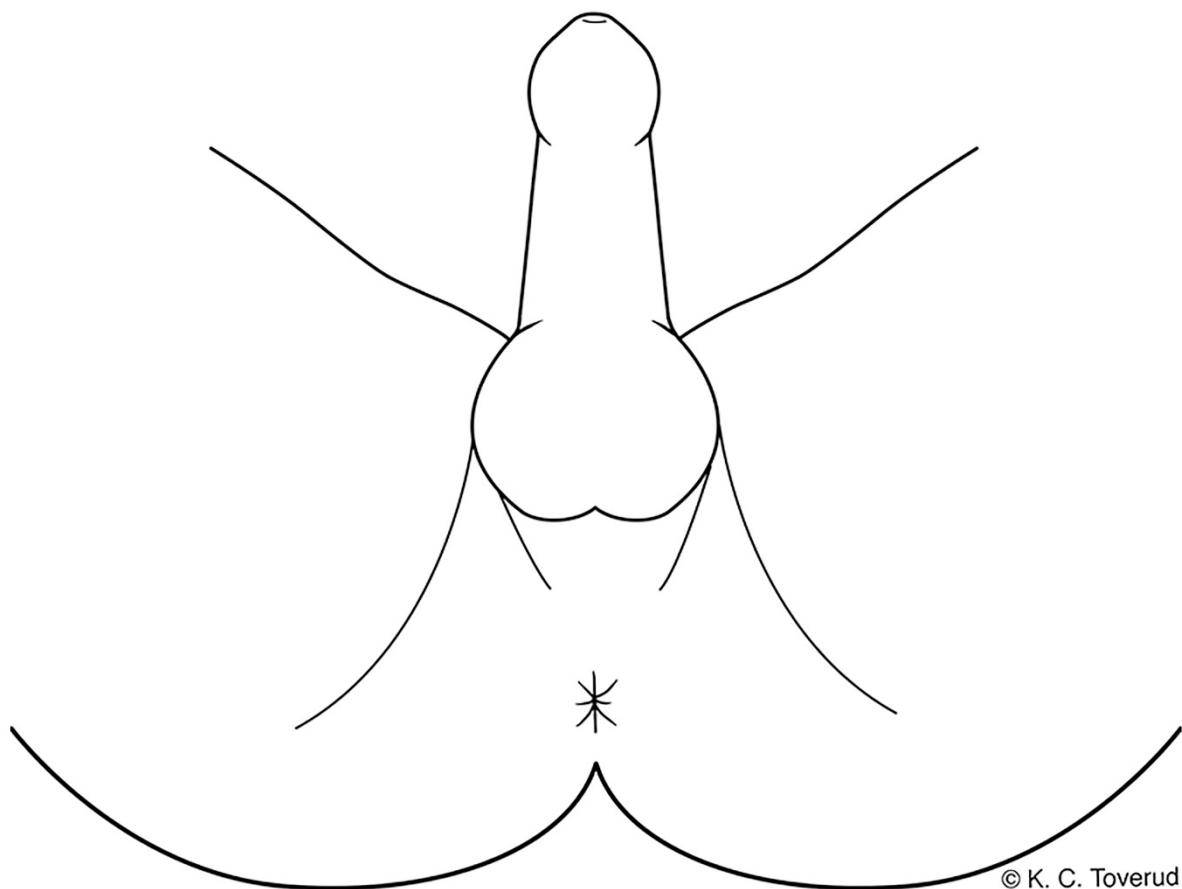

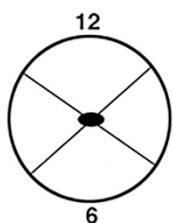

Endetarm / analkanal

